11/16/2014
01:11
Acquired
View: PA
Series: FLAT TOP
11-1 (ALL)

[12/16/2014 8:30:52 AM]
Patient: 101
101
100% Pixel
Original Resolution



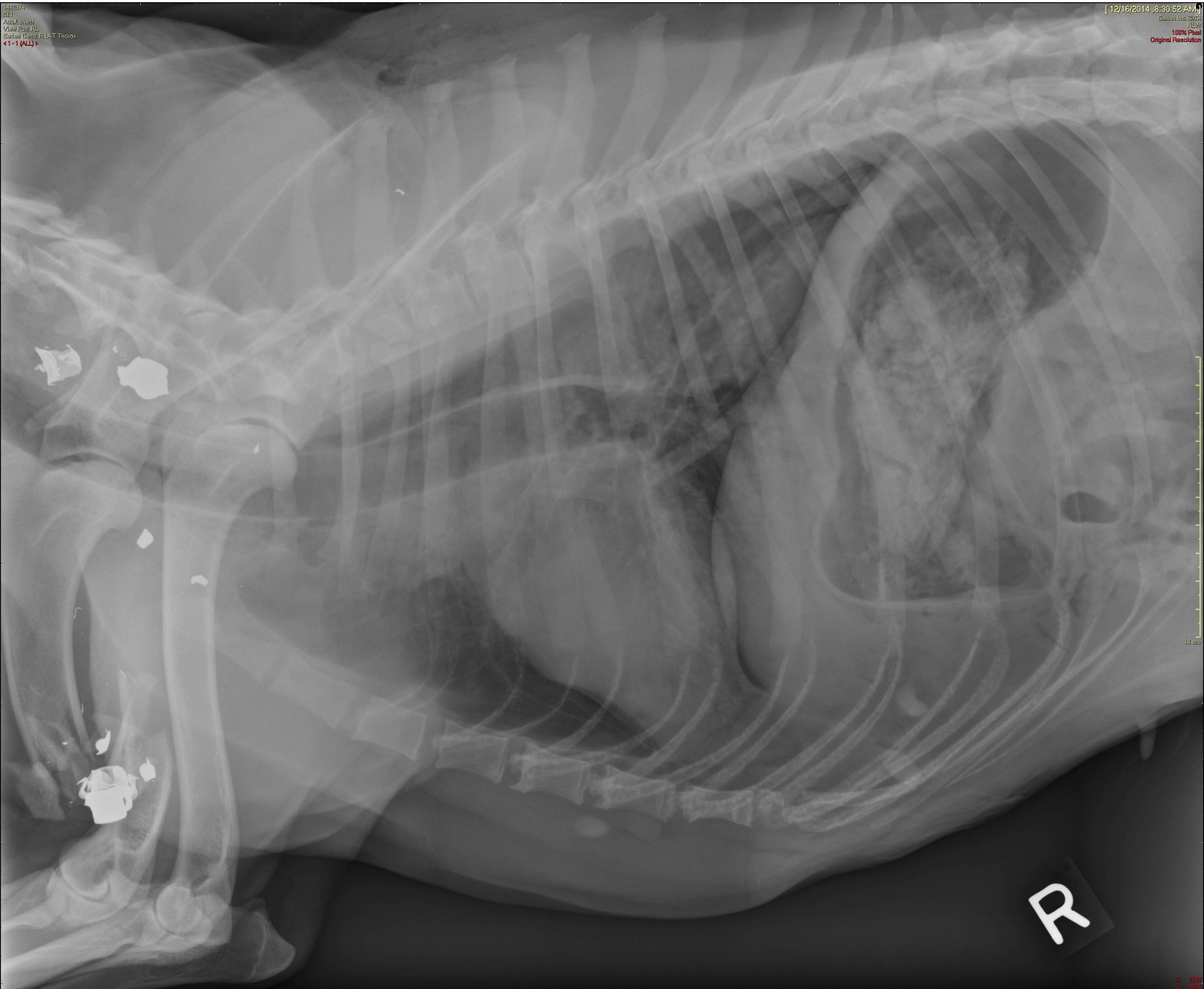

11/16/2014
01:11
Acquired
View: PA
Series: FLAT TOP
11-1 (ALL)









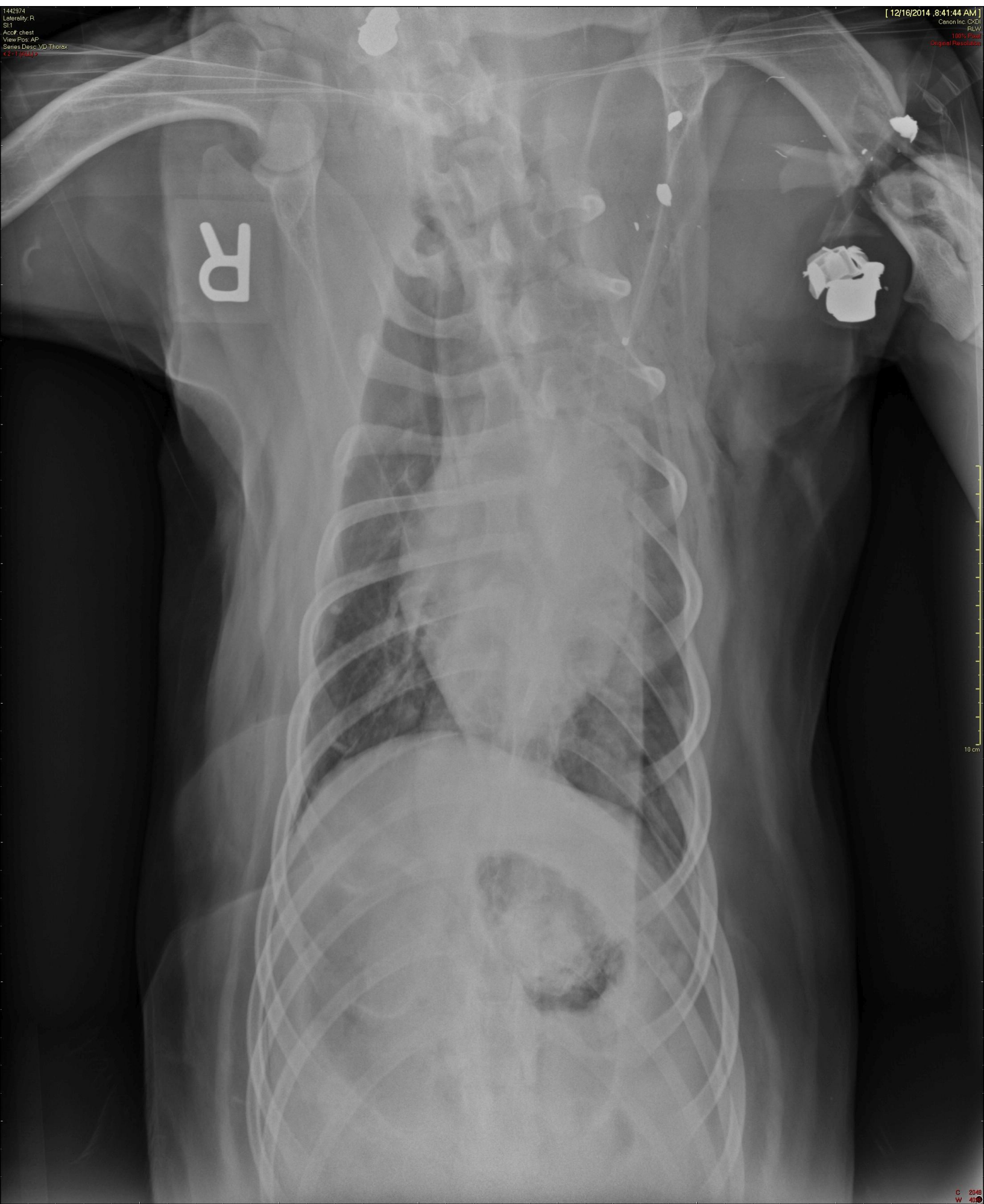

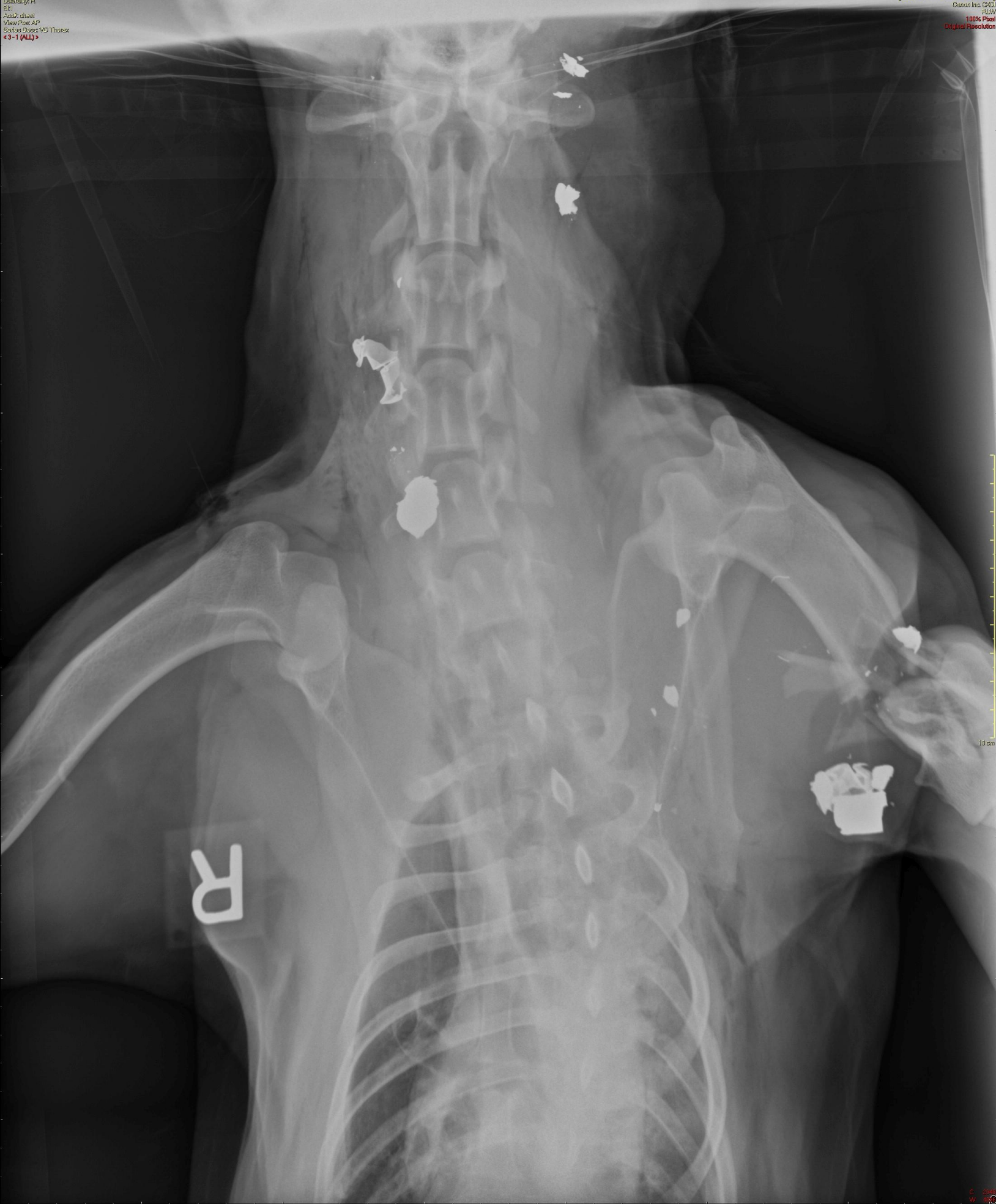

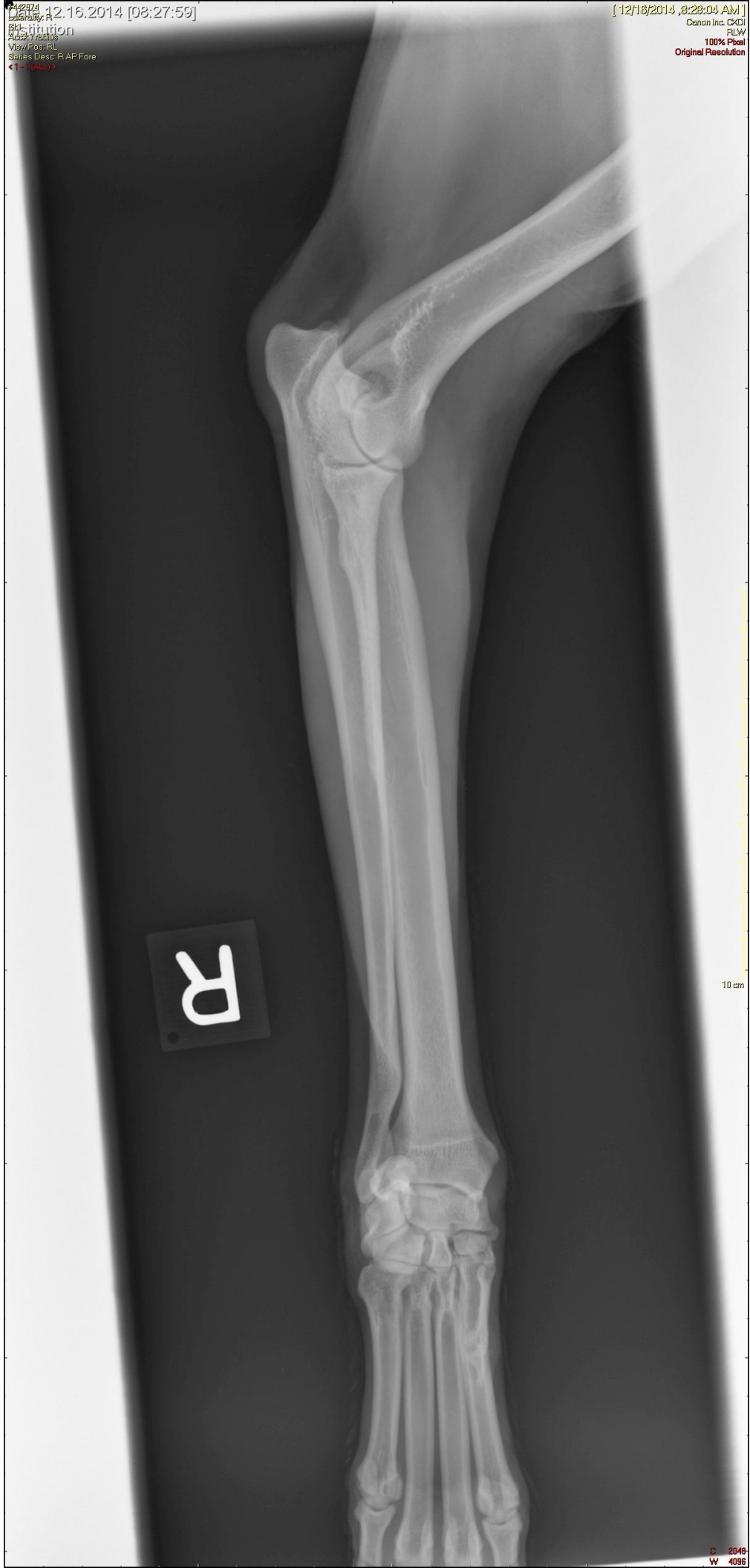

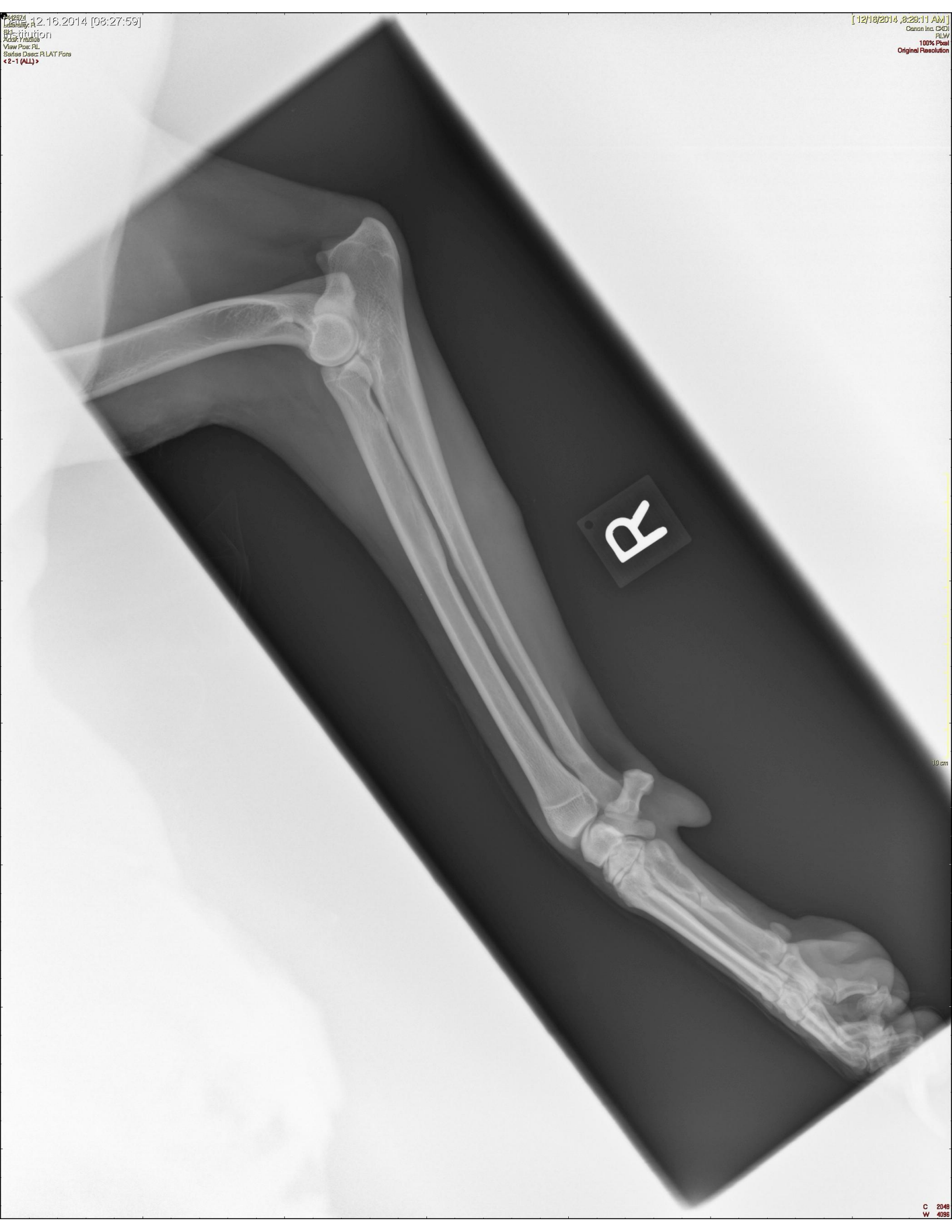

12.16.2014 [08:17:59]

Skull
View Pos: LL
Series Desc: R LAT Spine
<1-1 (LL)>

[12/18/2014 8:18:12 AM]

Canon Inc. CXDI
RLW
100% Final
Original Resolution



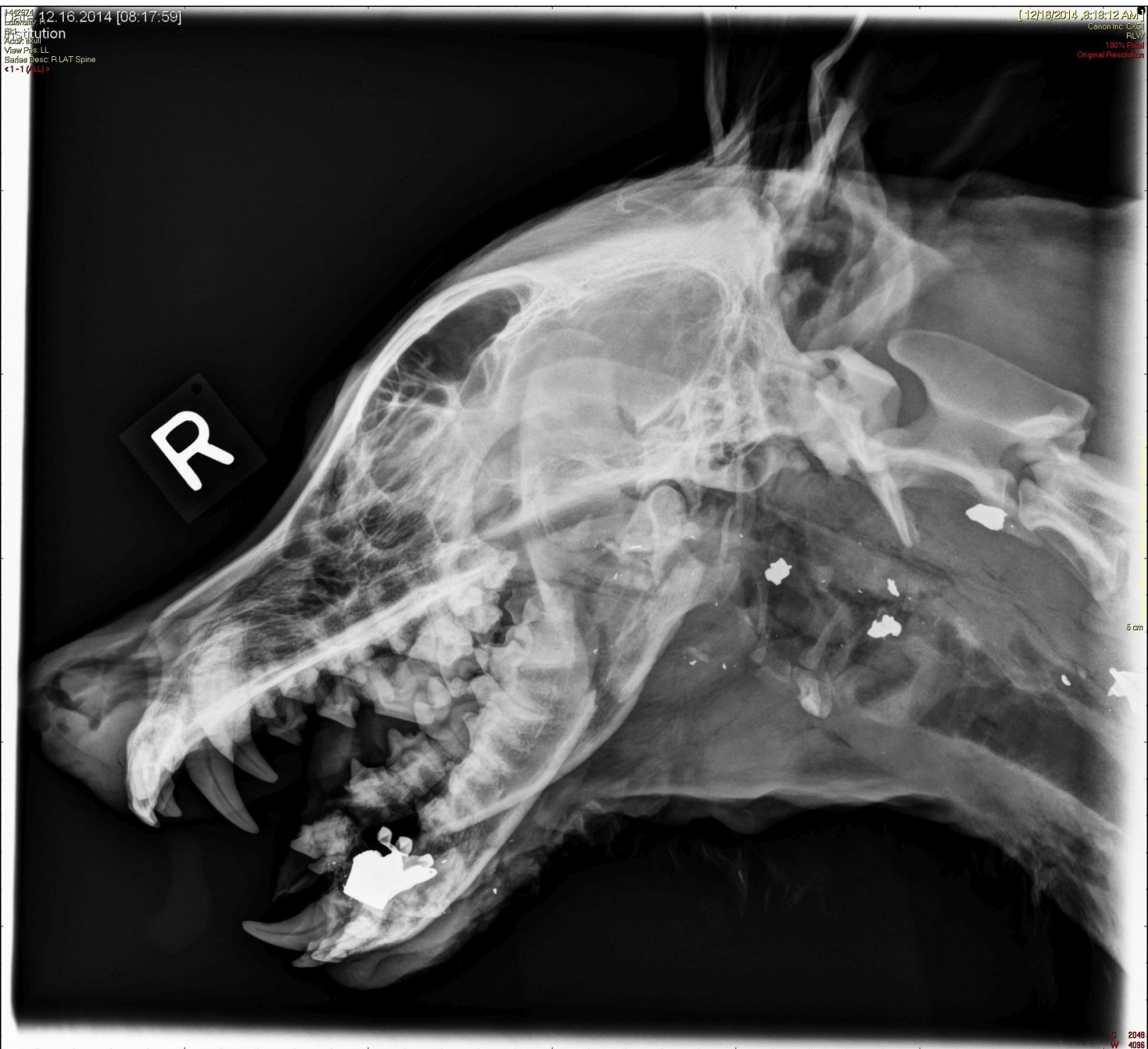

5 cm

2048
4096



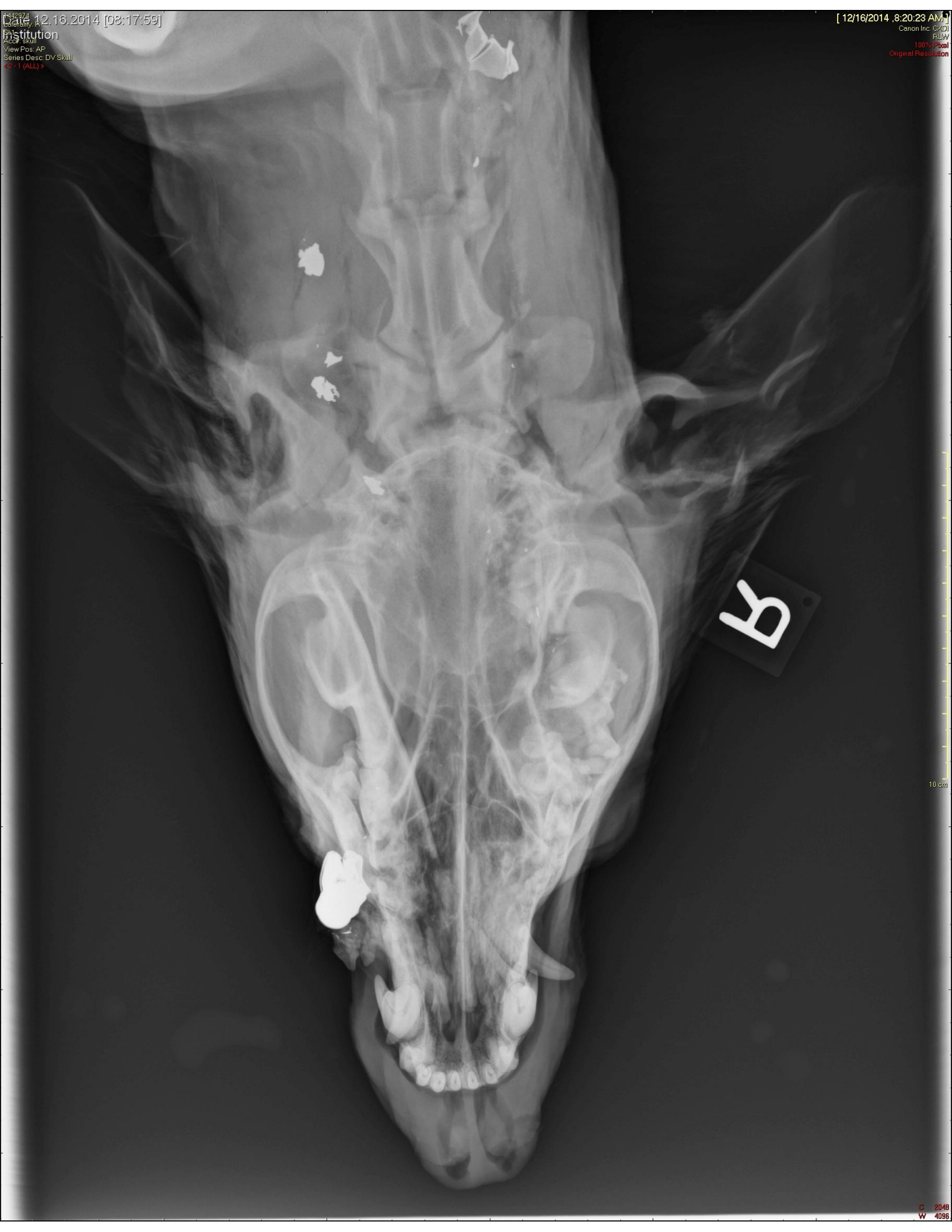

12/16/2014 08:17:59

stitution

Acc: skull

View Pos: AP

Series Desc: DV Skull

< 1 (ALL) >

12/16/2014 8:20:23 AM

Canon Inc. CXD

R/W

100% Pixel

Original Resolution

R

10 cm

C 2046
W 4096



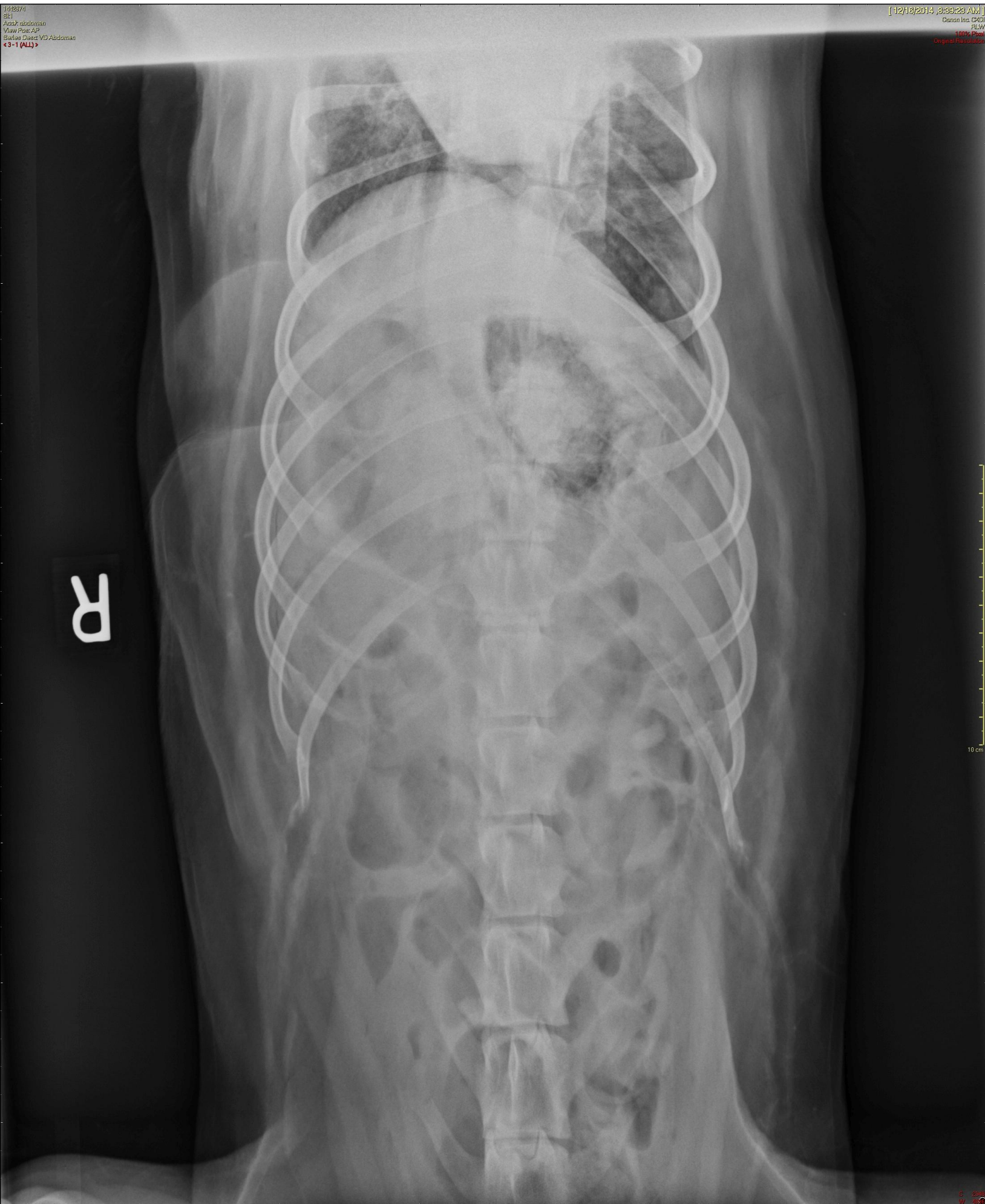

R

12.16.2014 [08:17:59]

Skull
View Pos: LL
Series Desc: R LAT Spine
<1-1 (RLL)>

[12/18/2014 8:18:12 AM]
Canon Inc. C&D
RLW
100% Final
Original Resolution



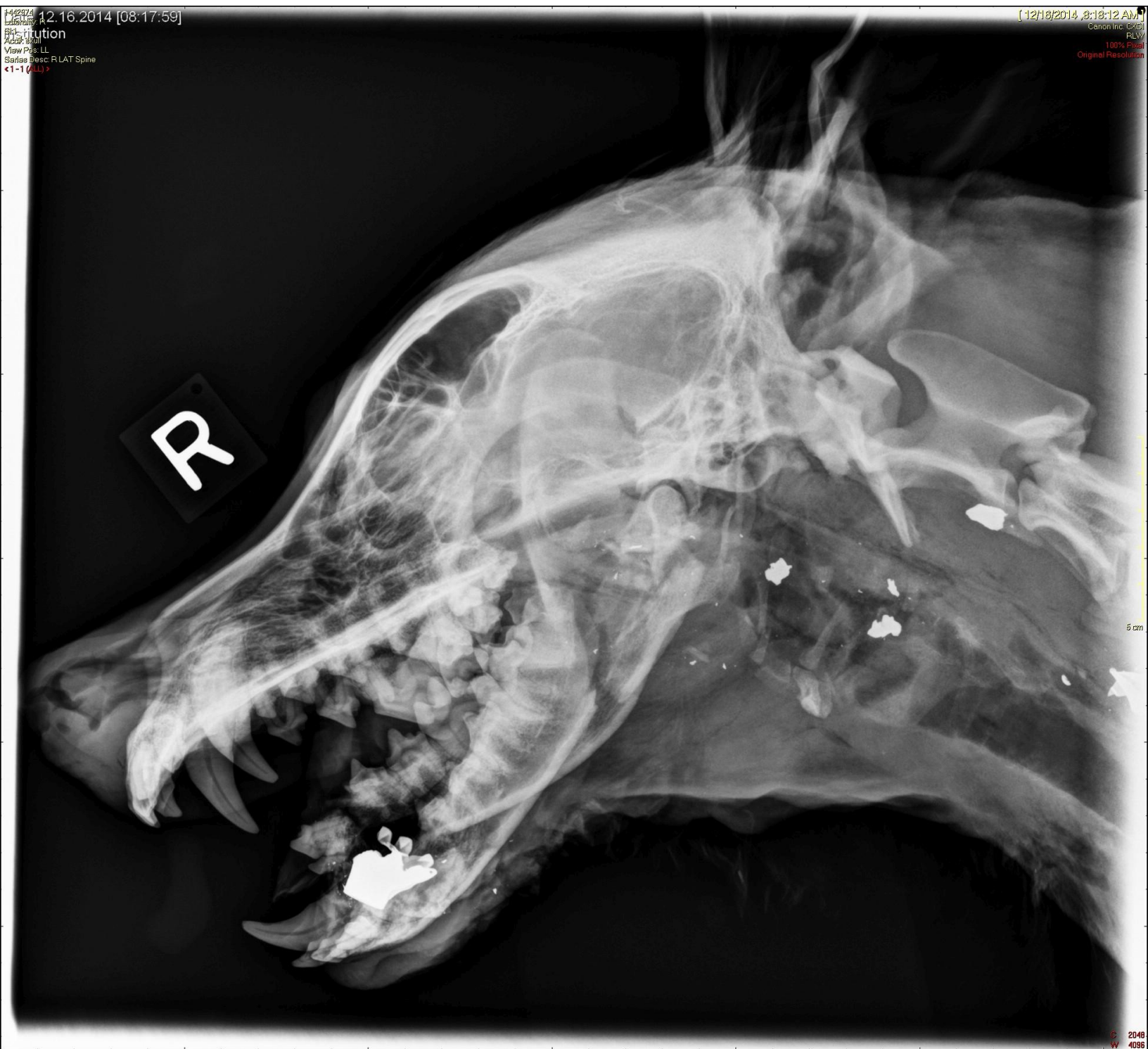

5 cm

2048
4096





12/16/2014 08:17:59

Prostitution

Acc: skull

View Pos: AP

Series Desc: DV Skull

< 1 (ALL) >

12/16/2014 8:20:23 AM

Canon Inc. CXD

R/W

100% Pixel

Original Resolution

R

10 cm

C 2046
W 4096



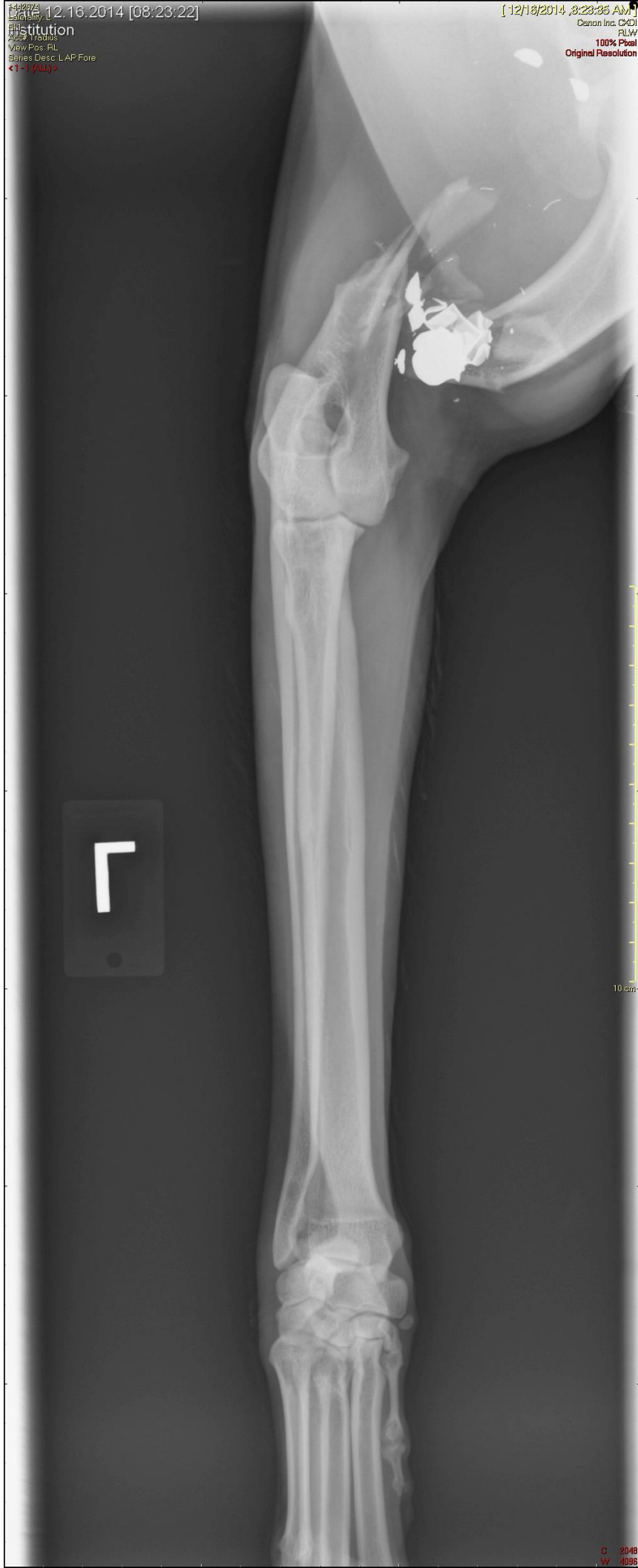

12/16/2014 [08:23:22]
Rt. humerus
Acetabulum
View Pos: LL
Series Data: L.LAT Fore
<2-1 (ALL)>

[12/16/2014 8:26:26 AM]
Canon Inc. CXD
RW
100% Post
Original Resolution



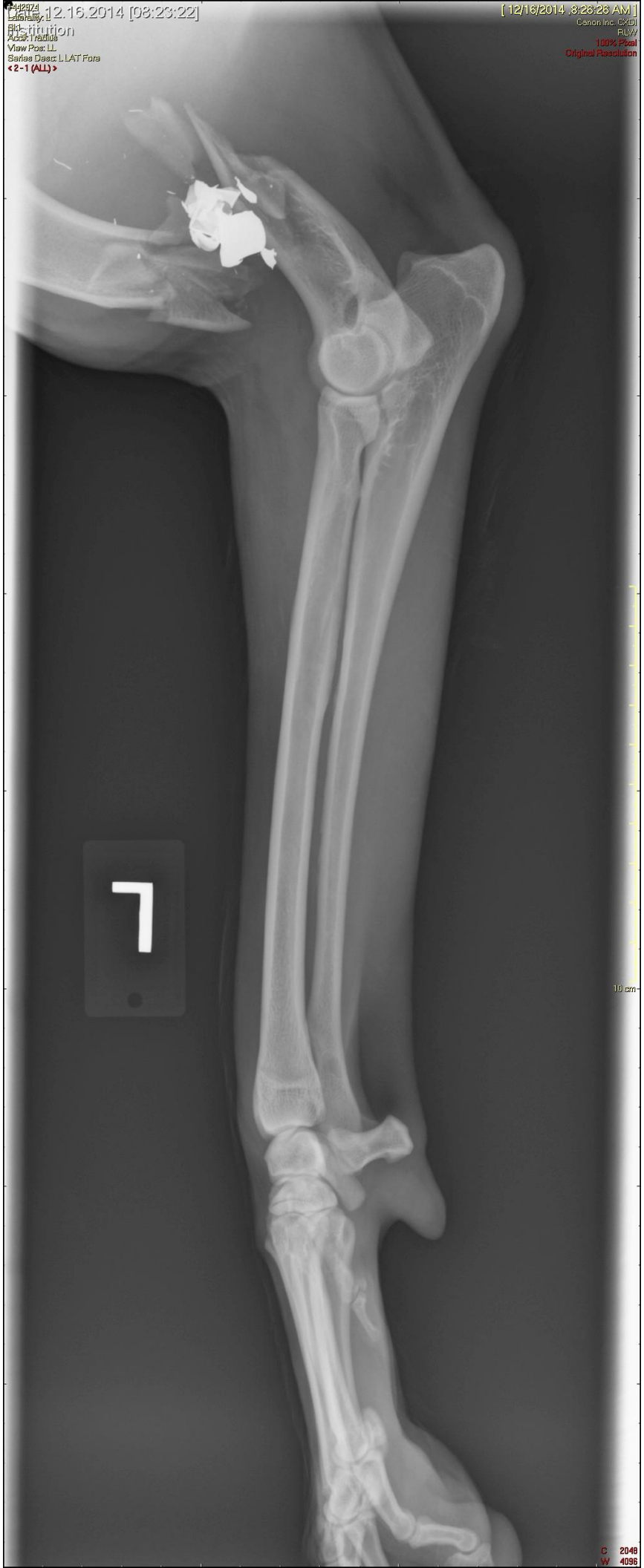

10 cm